## **Clinical Image**

## An Unexpected Hemorrhoidectomy Lesion

Ryan Yu<sup>1\*</sup>, Samih Salama<sup>1,2</sup> and Salem Alowami<sup>1,2</sup>
<sup>1</sup>Department of Pathology and Molecular Medicine,
McMaster University, Canada
<sup>2</sup>St. Joseph`s Hospital, Canada

\*Corresponding author: Ryan Yu, Department of Pathology and Molecular Medicine, McMaster University, HSC-2N22B, 1280 Main Street West, Hamilton, ON, Canada

**Received:** October 28, 2014; **Accepted:** October 31, 2014; **Published:** November 03, 2014

## **Clinical Image**

A 54-year-old woman presented with rectal bleeding. Anorectal examination showed a 2.5 cm polypoid lesion covered by skin at 9 o'clock, thought to be an external hemorrhoid, in continuity with internal hemorrhoids. Microscopic examination of the hemorrhoidectomy specimen showed a well-circumscribed dermal tumor comprised of tubules, cysts, and papillary folds projecting into cystic spaces (Figure A, H&E, 12.5x). The lumina were surrounded by a double cell layer consisting of an inner secretory cell layer and an outer myoepithelial cell layer (Figure B, H&E, 100x). The findings were consistent with hidradenoma papilliferum, an uncommon, benign skin adnexal tumor of apocrine differentiation. It presents in women, usually in the 3<sup>rd</sup> to 5<sup>th</sup> decades of life, as a small, fleshcolored nodule. Hidradenoma papilliferum occurs almost exclusively on the vulva and only occasionally in the perianal region, so it is usually not considered in the differential diagnosis of a perianal mass. Hidradenoma papilliferum has a malignant counterpart that must be excluded.

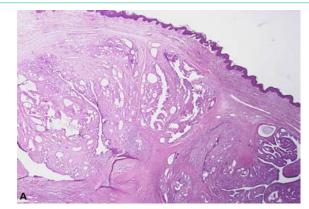

Figure A: A well-circumscribed dermal nodule, without connection to the epidermis, consisting of tubular, cystic, and papillary structures (H&E, 12.5x).

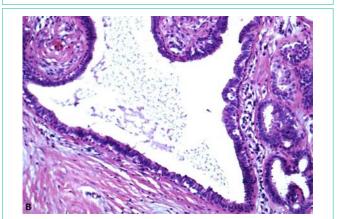

**Figure B**: A lumen lined by an inner layer of columnar cells and an outer layer of cuboidal cells with deeply basophilic nuclei (H&E, 100x).