

## Clinical Image

# Aortic Pseudoaneurysm: Tumor? Igg Related Disorder? Infection?

Xu Q, Shen N and Han Y\*

Department of Dermatology and Rheumatology of Sir Run Run Shaw Hospital, Zhejiang University School of Medicine, China

\*Corresponding author: Yongmei Han, Qingchun East Road No.3, Sir Run Run Shaw Hospital Building 2, Hangzhou, Zhejiang, China

Received: August 03, 2021; Accepted: September 02, 2021; Published: September 09, 2021

## Clinical Image

A 67-year-old man presented with 5-month fatigue and weight loss. He also had constipation and persistent abdominal pain two weeks before hospitalization. A blood test showed an ESR of 34mm/hour, CRP of 36.8mg/L, and a white cell count of 3600/mm<sup>3</sup> with 84.3% neutrophils. A decreased density mass wrapping the lower abdominal aorta on the left was noticed by enhanced CT scan, 42\*27mm in size with uneven enhancement (Panel A). Two weeks later, the mass aggressively developed into a size of 43\*56mm with an aneurysmal protrusion (Panel B). He was suspected of IgG4 related disorder, tumors such as sarcoma, and infection [1-3]. Tracing back his history, he used to work on the farm of Inner Mongolia, where is the endemic area for human brucellosis in China [4]. Finally, brucellosis infection was confirmed by serology, sample smear microscopy, fluid culture, and metagenomics sequencing after a CT guided puncture. Now the patient was discharged with a prescription of 6-week antibiotics and waiting for further assessments. Human brucellosis has a broad spectrum of clinical manifestations, which ranges from subclinical infection to a full-blown clinical picture with

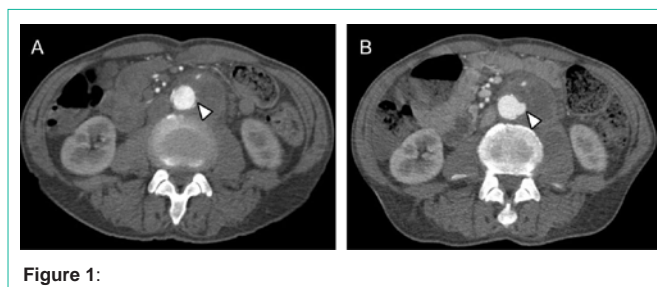

Figure 1:

an emphasis on muscular pain and night sweats [3]. Aorta wrapping brucellosis mass is a very rare complication [5,6] (Figure 1).

## References

1. MJ Cha, et al. Immunoglobulin G4-Related Periaortitis Involving the Aortic Arch Mimicking a Mediastinal Tumor. *The Annals of Thoracic Surgery*. 2017; 103: e267-e270.
2. Y Matsumoto, et al. A case of multiple immunoglobulin G4-related periarthritis: a tumorous lesion of the coronary artery and abdominal aortic aneurysm. *Human pathology*. 2008; 39: 975-980.
3. H Seo, et al. Undifferentiated intimal sarcoma mimicking a mycotic aneurysm. *Vasa*. 2019; 49.
4. Z-g Liu, et al. Seroprevalence of human brucellosis and molecular characteristics of *Brucella* strains in Inner Mongolia Autonomous region of China, from 2012 to 2016. *Emerging microbes & infections*. 2020; 9: 263-274.
5. S-J Park, M-N Kim, T-W Kwon. Infected abdominal aortic aneurysm caused by *Brucella abortus*: a case report. *Journal of vascular surgery*. 2007; 46: 1277-1279.
6. S Wang, et al. Endovascular treatment of thoracic aortic pseudoaneurysm due to brucellosis: A rare case report. *BMC infectious diseases*. 2017; 17: 1-4.