Open Access O Full Text Article

Clinical Image

Rare Presentation of Large Layered Left Atrial Thrombus

Gore Rosco*, Batal Omar and Corretti Mary

Department of Medicine, Johns Hopkins Hospital, USA ***Corresponding author:** Gore Rosco, Department of Medicine, Johns Hopkins Hospital, 600 N. Wolfe Street, Hospital Main Entrance - Sheikh Zayed Tower, Baltimore, MD 21287, USA, Tel: 410 955 3996; Email: roscogore@ usa.net

Received: May 20, 2014; **Accepted:** June 18, 2014; **Published:** June 20, 2014

A 79 year-old man with a trial fibrillation, bioprosthetic mitral and aortic valves presented to the emergency room with acute dyspnea. Warfarin was discontinued three years prior due to gastrointestinal bleeding. He was in sinus rhythm. A chest Computed Tomography (CT) scan performed for pulmonary emboli exhibited large left atrial thrombi. A cardiac CT showed a mural thrombus up to 2.8cm in thickness adherent to the left atrial wall (Figure 1). A Transeosphageal Echocardiogram (TEE) was performed to evaluate for mobile components to the thrombus. The TEE in the mid-esophageal four-chamber view (Figure 2) showed the thrombus adherent to the lateral and posterior left atrial walls without mobile components. The patient was placed on warfarin. Four months after discharge he was free of symptoms and CT showed reduction in the size of the thrombus. This case demonstrates the importance of oral anticoagulation even in patient with relatively high bleeding risk.

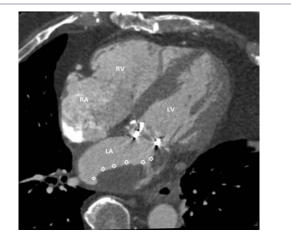

Figure 1: Multiplanar reconstruction showing a four chamber view of the heart with thrombus noted adherent to he left a trial walls (arrows). RV: right ventricle; RA: right atrium; LV: left ventricle; LA: left atrium.



