

Clinical Image

Subtotal Expulsive Prolapse of Intraocular Tissues

Tamym B*, Chabbar I, Bouzouba T and Berraho A
Service d'ophtalmologie B, hôpital de spécialités de rabat,
Morocco

***Corresponding authors:** Tamym Bouchra, Service
d'ophtalmologie B, hôpital de spécialités de rabat,
Morocco

Received: March 26, 2020; **Accepted:** April 16, 2020;

Published: April 23, 2020

Clinical Image

Subtotal expulsive prolapse of intraocular tissues complicating an extensive peri-limbal rupture of the right eyeball initiated at the level of an old trabeculectomy scar (Figure 1).



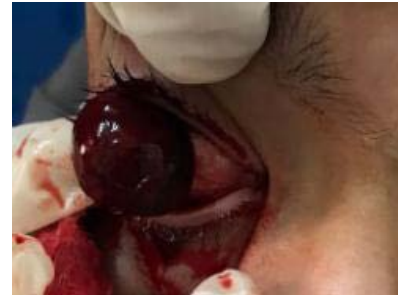

Figure 1: Image showing subtotal prolapse of intraocular tissues.