

Clinical Image

Sudden Cardiac Death in Williams Syndrome

Giannakoulas G*, Hadjimiltiades S and Karvounis H

Cardiology Department, AHEPA University Hospital, Aristotle University of Thessaloniki, Greece

*Corresponding author: George Giannakoulas, Cardiology Department, AHEPA University Hospital, Aristotle University of Thessaloniki, Greece

Received: September 04, 2016; Accepted: September 06, 2016; Published: September 27, 2016

Clinical Image

A 22-year-old man with a history of Williams syndrome and surgical repair of supra and subvalvular aortic stenosis, presented to the emergency department with a 3-month history of progressive dyspnoea. Chest x-ray showed signs of previous median sternotomy and cardiomegaly (Panel A). Transthoracic echocardiography showed relapse of the subaortic stenosis with significant aortic regurgitation (Panel B), severe mitral regurgitation (Panel C) and moderately impaired left ventricular systolic function with an ejection fraction of 40%. The patient was discharged on beta-blockers and vasodilators and was scheduled for an elective cardiac operation (mitral valve repair, aortic valve replacement and repair of the subaortic stenosis). However, while being at home, the patient experienced sudden



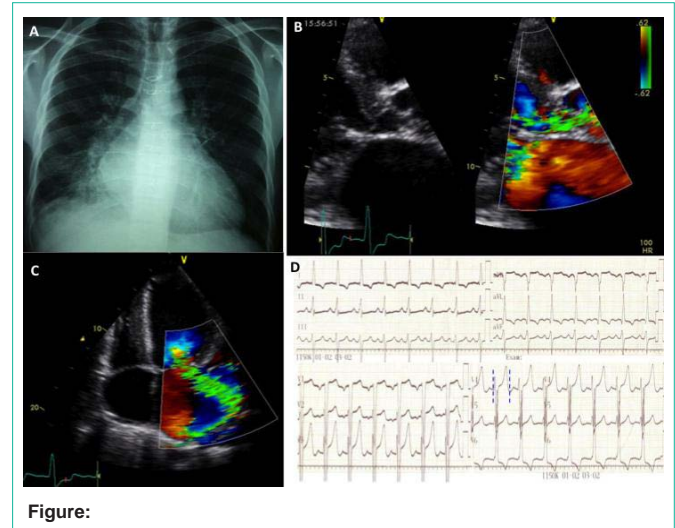

cardiac death. Retrospectively, after reviewing his 12-lead surface ECG, we realised that he had prolonged QTc interval (QTc in lead V4=500ms, Panel D). Abnormalities of cardiac repolarization are frequent in patients with William's syndrome and may be associated with the elevated risk of sudden cardiac death in these patients.