(Austin Publishing Group

Clinical Image

Symmetric Ulcerative Tumefactions on Buttocks

Hjira N* and Boui M

Department of Dermatology, University Mohammed V, Morocco

*Corresponding author: Hjira N, Department of Dermatology, University Mohammed V, Morocco

Received: March 26, 2017; **Accepted:** April 07, 2017; **Published:** April 14, 2017

Clinical image

A 24-year-old bodybuilder man presented with a two months history of a progressively enlarging painful lesion on the buttocks. On physical examination, the patient had 7 to 12 cm red-brownish infiltrated tumefactions, with ulcerations on surface symmetrically on outer face of buttocks without fistula (Figures 1a & 1b). There was no regional lymphadenopathy and no other abnormalities were found. The patient was revealed that he had intramuscular injections of anabolic androgenic steroids for 6 months (methandienone and nandrolone decanoate). Skin biopsy showed foreign body granulomatous reaction with multi-nucleated cell (Figure 2).

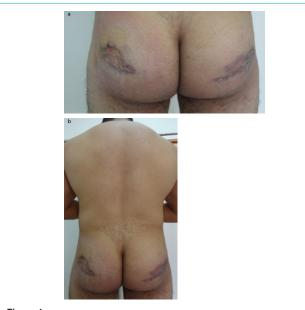

Figure 1:

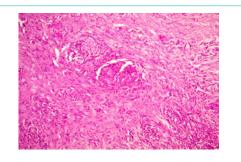

Figure 2:

Anabolic-Androgenic Steroids (AAS) abuse by the athletes has dramatically increased during the recent decades. They are used to improve athletic performance and male physical attractiveness [1].

Cutaneous manifestations develop early in the use of anabolicandrogenic steroids, allowing making an early diagnosis of AAS abuse in patients [2].

References

- van Amsterdam J, Opperhuizen A, Hartgens F. Adverse health effects of anabolic-androgenic steroids. Regul Toxicol Pharmacol. 2010; 57: 117-123.
- Walker J, Adams B. Cutaneous manifestations of anabolic-androgenic steroid use in athletes. Int J Dermatol. 2009; 48: 1044-8.